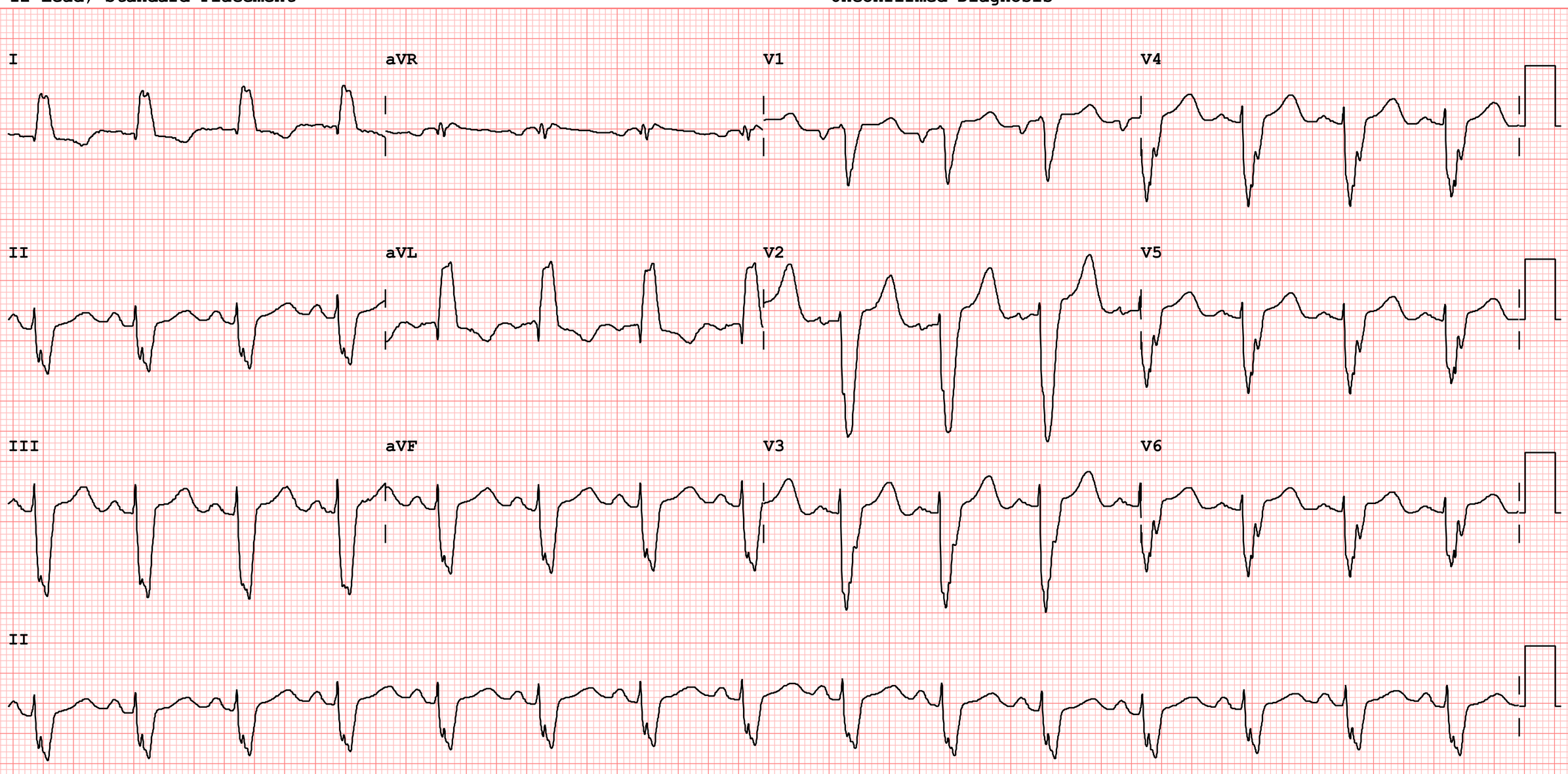
PALLELLA SHANKAR 05/04/2021 14:08:58

52 Years Male SRINIVASA HEART CENTRE,HNK,WGL.

Rate	90	. SINUS RHYTHM	normal P axis, V-rate 50- 99
RR	667	. LEFT ATRIAL ENLARGEMENT	P, P'>60mS, <-0.15mV V1
PR	186	. LEFT BUNDLE BRANCH BLOCK	QRSd>120, broad/notched R
QRSD	168		
QT	446		
QTcB	546		
QTcF	510		
--AXIS--			
P	90		
QRS	-61		
T	119		

- ABNORMAL ECG -

12 Lead; Standard Placement Unconfirmed Diagnosis



Device: Speed: 25 mm/sec Limb: 10 mm/mV Chest: 10.0 mm/mV F 60~ 0.15-150 Hz 100B CL P?